RESEARCH ARTICLE OPEN ACCESS



INHIBITORY EFFECTS OF TIMOLOL MALEATE AND ITS PRESERVATIVE BENZALKONIUM CHLORIDE ON CORNEAL EPITHELIAL MIGRATION IN A RABBIT ORGAN CULTURE SYSTEM

Shamin Mushtaq^{1, 2}, Anwar Ali Siddiqui³, Nikhat Ahmed^{1*}

¹Neurochemistry Research Unit, Department of Biochemistry, University of Karachi, PAKISTAN ²National Center for Proteomics, University of Karachi, ³Department of Biological and Biomedical Sciences, Aga Khan University, Karachi, PAKISTAN

ABSTRACT

Purpose: Timolol maleate, the ophthalmic solutions, is frequently prescribed for glaucoma, although the use of this drop is likely to interfere with wound healing in corneal surgeries. A possible factor that may influence rates of corneal wound healing is how the solutions are preserved. The purpose of this study to evaluate the effect of commercially prepared topical timolol maleate and its preservative benzalkonium chloride (BAC-) 0.0004% and 0.001% or its preservative free effect on the rate of corneal epithelial wound healing. Methods: In this study, New Zealand white rabbits corneas (n= 80) were removed and 7mm epithelia were abraded mechanically. The abraded corneal epithelia were incubated in modified supplemental hormonal epithelial media (SHEM) containing a) timolol maleate drop 0.005% and 0.05% supplied with BAC+ (0.001%) and b) BAC- (preservative free) timolol maleate (purified form) 0.005% and 0.05% and c) along with BAC+ 0.001% and 0.0004% concentration, d) only BAC with 0.001% and 0.0004% concentration. The media containing timolol maleate and BAC was replaced every 24 hours. Photographic documentation of Richardson stained, non-healed areas, was performed at time points 0, 24, 48, 72, 96 and 120 hours of post wounding. Results: The timolol maleate (0.05%) BAC accelerated wound healing and wound closure significantly (p<0.001), compared to controls. Delayed wound healing and wound closure at 120 hours was demonstrated only by timolol maleate drop at both concentrations (0.005% and 0.05%). Corneas treated only with BAC (0.001%) demonstrated delayed healing and wound closure was observed at 120 hours of post wounding. However, timolol maleate with relatively low concentration of BAC 0.0004% did not show any significant effect on wound healing (p<0.05). Conclusion: Corneal organ culture model has confirmed that topically applied timolol maleate inhibited corneal wound healing with its preservative BAC, although the appropriate randomized clinical assessment are essential to certify these reports.

 Received on:
 16th -Sept-2011

 Revised on:
 4th-Dec-2011

 Accepted on:
 4th - Dec-2011

 Published on:
 10th -Feb -2012

KEY WORDS

Timolol maleate; benzalkonium chloride,cornea; wound healing

*Corresponding author: Email: nikhat_ahmed14@yahoo.co.uk, alishamim99@yahoo.com; Tel: +92-21-9261300 Ext: 2346; Fax: 92-21-9261340

[I] INTRODUCTION

¥ IIOAB-India

Beta blockers eye drops contain preservative to prevent contamination during the treatment period of the patient. Preservatives for ophthalmic solutions include benzalkonium chloride (BAC), chlorobutanol, parahydroxybenzoates and polysorbate.

Timolol maleate has been the drug of choice in the treatment of ocular hypertension and associated glaucoma for over two decades [1-3]. Drug related complications including chronic systemic and ocular side effects as a result of prolonged usage are a major concern [4-8]. Among the ocular side effects, corneal re-epithelialization remains a debatable issue. While

some studies have reported β -blockers to significantly delay corneal epithelial wound healing [9-11], others strongly suggest non-deleterious effects on this phenomenon [12, 13].

One of the leading factors attributed to impaired wound healing following β -blocker administration is the presence of benzalkonium chloride (BAC), a preservative used in almost all β -blocker eye drop preparations. Numerous reports describe the preservative cytotoxicity which has been investigated extensively [16-18] and have revealed BAC to cause a delay in wound closure [14-16]. However it has been documented that

www.iioab.org

LOUZNAL



BAC alone does not appear to exert any effect on corneal epithelial wound healing [12].

The first evidence to a biological function for beta blocker in wound healing came from an early study indicating that beta blocker delayed skin wound healing in newt limbs [19]. However subsequent studies in other epithelia yielded conflicting results. For example, it has been reported that beta blocker either delay [10, 20] or enhance [12] corneal epithelial wound healing.

On account of the disparity in reported literature, a series of experiments have been designed for a better understanding of the extent of contribution of the commercially available β -blocker eye drop, timolol maleate and its preservative, BAC, and thereby, abet in the development of a safer therapeutic composition of the drug. Thus, our work uncovers the effects of timolol maleate, a commonly prescribed ophthalmic preparation, on corneal epithelial wound healing following buffering of the effects of BAC. Clearly, further investigation will improve our understanding of the corneal wound healing and hopefully escort to the development of new therapies to enhance wound healing.

[II] MATERIALS AND METHODS

2.1. Animals

New Zealand white rabbits (n= 40) weighing 2-3 kg used in this study was in conformity to the Declaration of Helsinki on the "Guiding Principle in Care and Use of Animals". Fresh eyes were obtained from a University slaughter house within 30 minutes following decapitation.

2.2. Wound Model

Rabbit corneal epithelial organ cultures were prepared as described previously [21, 22]. The Albino rabbit eyes were used to prepare migrating (n=60) and nonmigrating (n=20) corneal epithelia in organ culture. Four sets of experiment were performed in triplicates. The integrity of the corneas was checked with fluorescein. Rabbits with intact corneas were decapitated and their eyes processed immediately on ice. Following three washes in saline, the corneas were demarcated with a 7 mm trephine, and the epithelium within this region was subsequently removed with a scalpel blade (#10) under a dissecting microscope (Olympus M081). The corneas were then excised along 1-3 mm scleral rim, for non-migrating epithelium, excised similarly without scraping the epithelium and rinsed in Hanks Balanced Salt Solution (HBSS) (Sigma, St.Louis, MO) and disinfected for 5-7 minutes in antibiotic-antimycotic solution. The corneas were again rinsed in HBSS and transferred to modified Supplemental Hormonal Epithelial Media (SHEM) [24] containing fetal calf serum (5 %). The cultures were then incubated at 37 °C in a CO₂ incubator; media was replaced every 24 hours. The media containing beta blocker (timolol maleate)/or and BAC was also similarly processed.

2.3. Treatment Groups

The rabbit eyes were randomly assigned to one of four treatment group; each group consisted of twenty eyes. One group served as SHEM treated control. Timolol maleate and its trade names and manufacturers, vehicle, Benzalkonium chloride (BAC) are given in Table-1.

2.4. Drugs

Commercially available timolol maleate eye drop (0.5% Remington) was used with 0.05% and 0.005% concentrations. Preservative BAC free (BAC-) timolol maleate (purified form, Sigma-Aldrich) was also prepared with concentrations, similar to eye drop, 0.05% and 0.005% and (BAC-) (0.001% and 0.0004%). Timolol maleate and BAC were dissolved directly in SHEM medium to give the desired concentrations.

Table: 1. Timolol Maleate and BAC Treatment

Group	Treatment	Con. (%)	Trade Name	
1	SHEM (Control)	-	Sigma Aldrich	
	Timolol Maleate (D)	0.005	Remington Pharmaceutical	
2	Timolol Maleate (P) BAC-	0.005	Sigma Aldrich	
	Timolol Maleate (P) BAC+ Timolol Maleate (P) BAC+	0.005+0.0004% 0.005+0.001	Sigma Aldrich	
	Timolol Maleate (D)	0.05	Remington Pharmaceutical	
3	Timolol Maleate (P)BAC-	0.05	Sigma Aldrich	
	Timolol Maleate (P) BAC+ Timolol Maleate (P) BAC+	0.05+0.0004% 0.05+0.001	Sigma Aldrich	
4	BAC	0.0004% 0.001%	Sigma Aldrich	

2.5. Wound analysis

At 0, 24, 48, 72, 96 and 120 hours every cornea in each group was Richardson stained and its size with remaining epithelium defect was measured and photographed. For the statistical analysis, a one way ANOVA was applied. The results were presented as mean \pm SD and a value of p<0.05 is considered to be statistically significant.

[III] RESULTS

Corneas treated with the beta blocker timolol maleate in its drop and preservative free form along with BAC 0.001% showed delayed healing whereas timolol maleate with 0.0004% BAC did not show any significant delay. However, in corneas treated with SHEM (control) wound closure occurred at 72 hour of post wounding. A comparison of data obtained on the corneal epithelial wound healing (48 hours, which is the active phase of migration) rates of all organ culture preparations is summarized in **Table–2**. At 24 hours there was no difference in the wound healing rates among all the treated corneas. www.iioab.org



Treatment	Con (%)	Number of eyes	Rate of Healing at 48 hours (mm²/hr±SEM)	P-value compared with SHEM treated control	Time for wound closure (hours)
SHEM	-	6	0.61 ± 0.98	-	72
Timolol Maleate (D)	0.005	6 each	0.53 ± 1.88	P<0.001	120
Timolol maleate (P) BAC-	0.005]	0.58 ± 1.24		72
Timolol Maleate (P) BAC ⁺	0.0004		0.56 ± 1.46		72
Timolol Maleate (P) BAC ⁺	0.001		0.55 ± 1.57		96
Timolol Maleate (D)	0.05	6 each	0.50 ± 0.52		120
Timolol Maleate (P) BAC-	0.05		0.58 ± 0.10		72
Timolol Maleate (P) BAC ⁺	0.0004		0.57 ± 1.47	P<0.001	72
Timolol Maleate (P) BAC+	0.001		0.52 ± 1.47		96
BAC only	0.0004		0.59 ± 0.99 0.48 ± 1.77	P<0.05	96 120

Table. 2: Rate of Corneal Epithelial Wound Healing at 48 Hours of Post Wounding.

The corneas treated with beta blocker timolol maleate drop (Remington) 0.005% which contained BAC (0.001%) showed wound closure at 120 hours. Whereas at the same concentration of timolol maleate preservative free BAC- group of corneas showed wound closure at 72 hour. We observed a delay in wound healing and subsequent wound closure at 96 hours (p< 0.001) in corneas treated with a combination of 0.001% BAC with 0.005% timolol maleate , whereas 0.0004% BAC with 0.005% timolol maleate did not show any significant difference [Figure-1].

Corneas treated with timolol maleate drop 0.05% [Figure- 2] and its preservative free form showed wound closure at 120 and 72 hours respectively whereas 0.0004% BAC with 0.05% timolol maleate revealed no significant effect on the rate of healing. Timolol maleate with 0.001% BAC took longer time to heal and the wound closure occurred at 96 hours of post wounding (p<0.001). Similarly only BAC 0.001% treated corneas showed delayed wound closure compared to the control and it also profoundly impedes wound closure at 120 hours [Figure- 3]. However, we observed facilitated wound healing in corneas treated with 0.0004% BAC alone (p<0.05) following wound closure at 96 hours [Figure- 4 A, B, C].

[IV] DISCUSSION

Corneal epithelial wound healing following exposure to varying concentrations of the tested commercial ophthalmic solutions timolol maleate was prompted in the absence of preservative (BAC).

Numerous reports described the toxic effect of beta blockers along with their preservative, BAC, disparity in peer-reviewed literature demand more extensive studies to better understand the contribution of each in corneal toxicity [2, 3, 19].

The present study was conducted to investigate the extent of inhibitory effect on corneal epithelial wound healing induced by the commercially available β -blocker, Timolol maleate, following buffering of the effects of its preservative, BAC. These effects on ocular surface tissue may be caused in part by preservatives usually applied with the therapeutic agent [25].

Corneal epithelial healing rates in response to an abrasion in organ cultures were carried out, which is a well established experimental means of evaluating corneal toxicity [26]. In the present organ culture model we considered it appropriate to determine the optimum concentration of BAC at which the rate of healing was similar to that of the untreated controls. This

17

THE JOURNAL



buffering effect was found to occur at a concentration of 0.001% of BAC. On the contrary the same concentration of preservative (0.001%) in the presence of two different concentrations of Timolol maleate, (0.005% and 0.05%) induced a delay in the wound healing rate. Our observations are consistent with a number of studies that have reported β -blockers to inhibit corneal re-epithelialization [10, 11] and BAC to significantly retard wound healing upon prolonged use [10]. Trope et al [9] showed Betagan treated corneas to induce mild superficial epithelial changes with loss of microvilli or slight

desquamation.

It is noteworthy that levobunolol, the β -blocker by itself has shown little effect on the corneal epithelial surface [13] and additionally enhanced the rate of wound healing [12]. Interestingly, BAC, which was found to disrupt the integrity of the outermost corneal epithelial layers, enhanced the transcorneal levobunolol flux and reduced its extent of metabolism [26]. This may provide an explanation for the combined toxic effect of BAC and levobunolol.

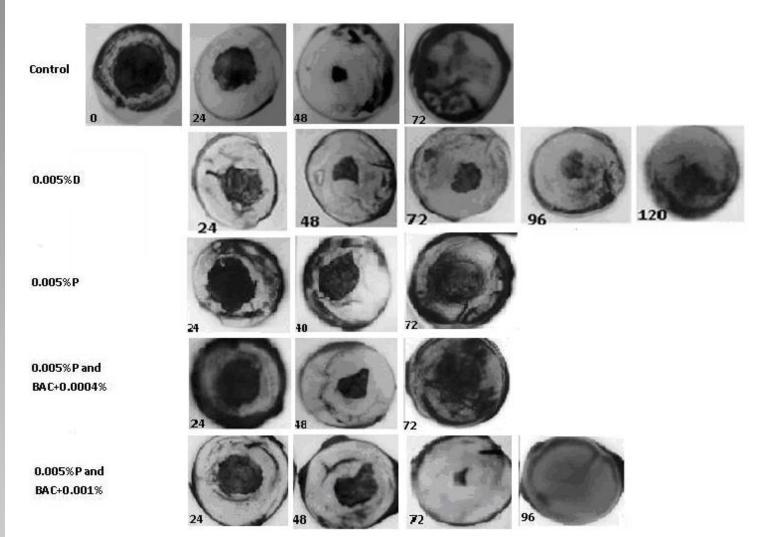

Fig. 1: Corneal epithelia treated with timolol maleate (Drop 0.005% and BAC- 0.005% with combination of BAC+ 0.0004% and 0.001% concentration. Wound healing was observed at different time interval represents 24, 48, 72, 96 and 120 hours. Scraped cornea after harvesting of epithelium 0 hour, arrows indicates 7 mm scraped region. At 72 hours, complete wound closure occurred at this time point in control. Corneas visualized with Richardson stain show the migrating epithelial cell from the wound margin to the center of wound.

18



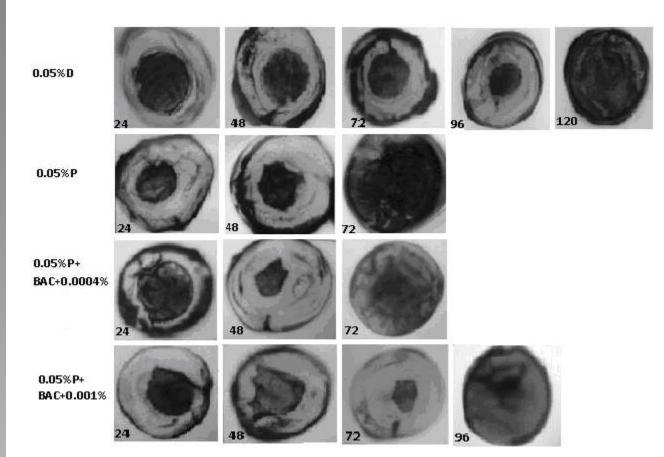

Fig. 2: Corneal epithelia treated with timolol maleate (Drop 0.05% and BAC- 0.05% with combination of BAC+ 0.0004% and 0.001% concentration. Wound healing was observed at different time interval represents 24, 48, 72, 96 and 120 hours. At 72 hours, complete wound closure occurred at this time point in control. Corneas visualized with Richardson stain show the migrating epithelial cell from the wound margin to the center of wound.

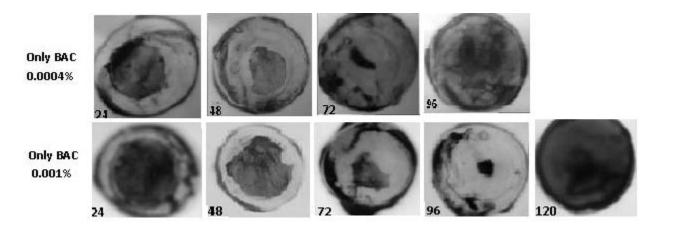

Fig. 3: Corneal epithelia treated with only BAC 0.0004% and 0.001% were analyzed for wound healing at different time interval represents 24, 48, 72, 96 and 120 hours of post wounding. Corneas visualized with Richardson stain show the migrating epithelial cell from the wound margin to the center of wound.

19



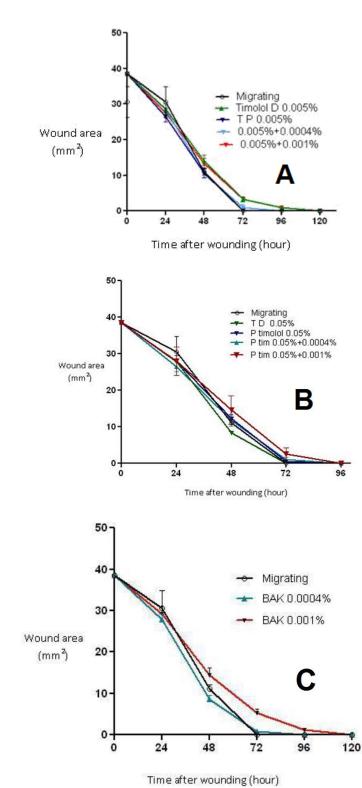

0.001%. (B) Timolol maleate 0.05% BAC- and BAC+ 0.0004% and 0.001% concentrations (C) only BAC 0.0004% and 0.001% with control (without treatment) normal migrating corneal epithelia in organ culture. This shows average epithelial wound area at 24, 48 and 72 hours after wounding. The figure shows the phases of wound healing 0-24, 24-48, 48-72, 72-96 and 96-120 hours. Time to complete wound closure is seen at 72 hours in control group (without treatment). Each value represents six corneas and error bar indicates SEM.

This study convincingly indicates that following buffering of the adverse effects of BAC, timolol maleate remains a potential hazard for the corneal wound healing. The BAC, which is used as a preservative in almost all beta-blockers, has shown inhibition in the rate of healing of the corneas [Figure- 4 A, B, C]. In the light of our results it is doubtful whether the concentrations to which the corneal epithelium is exposed to beta blockers (containing preservative) after surgeries in the common clinical therapeutics doses should be continued. Further investigations of individual components of beta blockers are necessary to fully understand ophthalmic solution cytotoxicity

FINANCIAL DISCLOSURE

This work is not supported by any grant.

CONFLICTS OF INTERESTS

The authors declare no conflicts of interest.

REFERENCES

- [1] Tan AY, LeVatte TL, Archibald ML, et al. [2002] Timolol concentrations in rat ocular tissues and plasma after topical and intraperitoneal dosing. *J Glaucoma* 11:134-142.
- Zimmerman TJ. [1993] Topical ophthalmic β-blockers: a comparative review. J Ocul Pharmacol 9:373–384.
- [3] Zimmerman TJ and Kaufman HE. [1977] Timolol: A □adrenergic blocking agent for the treatment of glaucoma. *Arch Ophthalmol* 95: 601–604.
- [4] Everitte DE and Avoron J. [1990] Systemic effects on medications used to treat glaucoma. Ann Intern Med 112: 120–150.
- [5] Ohtsuki M, Yokoi N, Mori K, et al. [2001] Adverse effects of β-blocker eye drops on the ocular surface. *Nippon Ganka Gakkai Zasshi*; 105:149–154.
- [6] Koraszewska-Matuszewska B. [1999] Pharmacotherapy of congenital glaucoma in young children. *Klin Oczna* 101:393– 396.
- [7] Thygesen J, Aaen K, Theodorsen F, et al. [2000] Short-term effect of latanoprost and timolol eye drops on tear fluid and the ocular surface in patients with primary open-angle glaucoma and ocular hypertension. *Acta Ophthalmol Scand* 78:37–44.
- [8] Herreras JM, Pastor JC, Calonge M, Ansensio VM. [1992] Ocular surface alteration after long-term treatment with an antiglaucomatous drug. *Ophthalmology* 99: 1082–1088.

20



- [9] Trope GE, Liu GS, and Basu PK. [1998] Toxic effects of topically administered Betagan, Betoptic, and Timoptic on regenerating corneal epithelium. J Ocul Pharmacol 4:359– 366.
- [10] Haruta Y, Ohashi Y, and Matsuda S. [1997] Corneal epithelial deficiency induced by the use of β-blocker eye drops. *Eur J Ophthalmol* 7:334–339.
- [11] Liu GS, Trope GE, Basu PK. [1990] β -adrenoceptors and regenerating corneal epithelium. J Ocul Pharmacol 6:101– 112.
- [12] Reidy JJ, Zarzour J, Thompson HW, Beuerman RW. [1994] Effect of topical β -blockers on corneal epithelial wound healing in the rabbit. Br J Ophthalmol 78:377–380.
- [13] Follmann P, Varga M, Daroczy J. [1989] The effect of timolol, betaxolol and levobunolol on the surface of rabbit cornea. *Int Ophthalmol* 13:81–84.
- [14] Tripathi BJ, Tripathi RC, Koli SP. [1992] Cytotoxicity of Ophthalmic preservatives on human corneal epithelium. *Lens Eye Tox Res* 9:361–375.
- [15] Kossendrup D, Wiederholt M, Hoffmann F. [1986] Influence of cyclosporin A, dexamethasone, and benzalkonium chloride on corneal epithelial wound healing in the rabbit and guinea pig eye. *Cornea* 4:177–181.
- [16] Collin HB, Grabsch BE. [1982] The effect of ophthalmic preservatives on the healing rate of the rabbit corneal epithelium after keratectomy. *Am J Optom Physiol Opt* 59:215–222.
- [17] D'Angelo G, Lambiase A, Cortes M, et al. [2003] Preservative-free diclofenac sodium 0.1% for vernal keratoconjunctivitis. Graefe's. Arch Clin Exp Ophthalmol 241: 192–195.

- [18] Green K, Johnson RE, Chapman JM, et al. [1989] Preservative effects on the healing rate of rabbit corneal epithelium. *Lens Eye Toxic Res* 6:37–41.
- [19] Donaldson DJ, Mahan JT. [1984] Influence of catecholamines on epidermal cell migration during wound closure in adult newts. Comp *Biochem Physiol C*. 78: 267–270.
- [20] Liu GS, Trope GE, Basu PK. [1990] Beta adrenoceptors and regenerating corneal epithelium. J Ocul Pharmacol 6: 101– 112.
- [21] Mushtaq S, Naqvi ZA, Siddiqui AA, et al. [2007] Changes in albumin precursor and heat shock protein 70 expression and their potential role in response to corneal epithelial wound repair. *Proteomics* 7: 463–468.
- [22] Mushtaq S, Zulfiqar A Naqvi, Anwar A. Siddiqui, and Nikhat Ahmed. [2007] Albumin Precursor and Hsp70 modulate corneal wound healing in an organ culture model. *Acta Histochemica* 113(1):36–42.
- [23] Zieske JD, Gipson IK. [1986] Protein synthesis during corneal epithelial wound healing. *Invest Ophthalmol Vis Sci* 27: 1–7.
- [24] Tan AY, LeVatte TL, Archibald ML, et al. [2002] Timolol concentrations in rat ocular tissues and plasma after topical and intraperitoneal dosing. *J Glaucoma* 11:134–142.
- [25] Crossen CE, Klyce SD, Beuerman RW. [1986] Epithelial wound closure in the rabbit cornea: a biphasic phase. *Invest Ophthalmol Vis Sci* 27:464–473.
- ^[26] Ashton P, Wang W, Lee VH. [1991] Location of penetration and metabolic barriers to levobunolol in the corneal epithelium of the pigmented rabbit. *J Pharmacol Exp Ther* 259:719–724.