ISSN: 0976-3104 **REGULAR ISSUE** Chavan and Bhongade

CASE REPORT

OPEN ACCESS



SOFT TISSUE RIDGE AUGMENTATION IN MAXILLARY ANTERIOR REGION BY USING DOUBLE FOLD PALATAL CONNECTIVE TISSUE PEDICLE GRAFT-A CASE REPORT

Ramesh Chavan^{1*} and Manohar Bhongade²

¹ Dept. of periodontics and implantology, Maitri dental college and research centre, Anjora Durg, Chattisgarrh, INDIA ²Dept. of periodontics and implantology,Sharad pawar dental college,Deemed university, Sawangi (meghe), Wardha, 442001, Maharashtra, INDIA

ABSTRACT

Background: The evolution of periodontal plastic surgical techniques allowed the clinician to meet growing expectations and demands of today's dental patient. Newer techniques are evolving in restorative dentistry and periodontics to treat these defects to improve the esthetics, form and functions of the dentition. Aims: To evaluate the outcome of double fold palatal connective tissue pedicle graft in Class III ridge defect in esthetic region. Case description: A 35-year old man presented with localized alveolar ridge deformity in maxillary anterior region was treated by double fold palatal connective tissue pedicle graft. Six months post surgically, soft tissue ridge augmentation resulted in 100% restoration of deficient ridge in anterior dentition. Discussion: Long term growth and development of clinical research in soft tissue and hard tissues has been provided a means of treating problems of inadequate alveolar ridges necessary for restorative procedures. Multiple surgical procedures may required to achieve predictable results. The technique described in this case report allows the graft to be folded before it is placed under the vestibular flap, favoring the gain in tissue volume with promising results without any postsurgical complication. Conclusion: soft tissue ridge augmentation resulted in 100% restoration of Class III ridge defect in anterior dentition. Clinical significance: As the thickness of connective tissue graft is limited in anterior palatal region, this technique is predictable for all types of ridge defects and can be used for routine patients.

Received on: 30-March-2011 Revised on: 24th-July-2011 Accepted on: 12th Sept-2011 Published on: 31st -Jan-2012

KEY WORDS

Ridge Augmentation, Pedicle Connective Tissue Graft, Esthetics

*Corresponding author: Email: drrameshperio@gmail.com; Tel: 09503529926; Fax: 07152 287731

[I] BACKGROUND

A localized alveolar defects are frequently found in partially edentulous patients that impairs the prosthetic restoration of damaged ridge area causing esthetic, phonetic, and oral hygiene complications. These defects are associated with the deficit in volume of bone and soft tissues within the alveolar process resulting from traumatic tooth extractions, advanced periodontal diease or periapical pathologies, developmental defects, external trauma, and tumors. Siebert (1983) 1 identified three basic ridge deformities- Buccolingual loss of tissue (class I), Apicocoronal loss of tissue (class II) and combination of Buccolingual-Apicocoronal loss of tissue (class III).

Over the last decade, advancements and modifications in technologies in the field of restorative dentistry and periodontics have been able to achieve best results to restore form, function and esthetics of the patient. Reconstructive procedures for the deformed alveolar ridge have evolved guided bone regeneration 2, 3, 4, 5, 6, 7, bone graft and soft tissue graft beneath the flap or in tunnel made in the damaged ridge area 8,9,10. Soft tissue

graft employed for ridge augmentation include use of free gingival or onlay graft, using the palate as a donor area, as proposed by Seibert and subepithelial connective tissue graft implanted in a tunnel or pouch prepared in the mucosa that lines the defect. However, each procedure presents certain limitations.

New techniques are constantly being developed to treat alveolar ridge defects. Gasparini (2004) 11 proposed a surgical procedure to treat localized alveolar ridge defects in posterior segment by using "double-fold connective tissue pedicle graft." Therefore, the purpose of this case report was to clinically evaluate the effectiveness of double-fold connective tissue pedicle graft to augment localized alveolar ridge defect in anterior dentition.

节侧



[II] CASE DISCRIPTION

A 35-year old man presented with localized alveolar ridge deformity in maxillary anterior region as a result of the extraction of the right central incisor due to trauma 1 year earlier. A clinical examination of the maxillary alveolar ridge revealed a Seibert Class III defect (combined apicocoronal, Figure— 1, and buccolingual, Figure— 2, loss of tissue height). A localized ridge augmentation was necessary to obtain esthetic prosthetic reconstruction and then it was decided to augment the ridge with double fold connective tissue pedicle graft. A provisional restoration was made prior to the surgery. The shape of the teeth, an axial inclination, emergence profile of the teeth and the embrasure form for provisional restoration were exact prototype of the final prosthesis was constructed. The provisional prosthesis was used to help in shaping the outline of the augmented ridge to the desired form during healing. Informed consent was obtained from the patient.

Immediately prior to the surgical procedure the patient was instructed to rinse for 30 seconds with 0.2% chlorhexidine gluconate solution. The area subjected to surgery was anaesthetized by nerve block and infiltration anaesthesia using local anaesthetic solution 2% Xylocaine with 1:1, 00, 000 epinephrine. The technique involved reflection of a thin epithelial connective tissue flap toward the palate for exposing underlying connective tissue [Figure—3]. A full-thickness vertical incision was made from the mesial aspect of the crest of

the deformed ridge toward the palatal aspect. The length of the incision was depending on the length of connective tissue graft desired. The palatal incision met a partial-thickness horizontal incision made on the crest of the edentulous ridge. An intracrevicular incision palatal to the right lateral incisor and canine was made while preserving the central papilla. The reflection of a thin epithelial connective tissue flap was initiated at the crest of an edentulous ridge to expose the underlying connective tissue. The desired graft was then outlined by the first vertical incision made along the mesial extent and fullthickness incisions were made along the mesial and distal extent of defect extending in such a way that the mesiodistal size of graft exceeds almost double the mesiodistal size of the ridge defect. Then, the connective tissue graft was reflected by blunt dissection with a back-action periosteal elevator [Figure 4]. The reflection of palatal connective tissue graft was initiated at the apical or medial end, reflecting further coronally to reach the crest of the ridge defect. From the ridge crest, sharp dissection was performed near the periosteum to create a pouch [Figure 5] between the alveolar mucosa and underlying bone on medial surface. The distal half of the connective tissue graft was then folded below the mesial half, giving rise to the first fold. With the help of a resorbable suture from the labial surface, the whole graft was rolled into the labial pouch, giving rise to the second fold. The graft was secured with the same suture [Figure -6, -7]. The palatal epithelial-connective tissue flap was replaced on the denuded bone and secured with nonresorbable sutures [Figure-8].

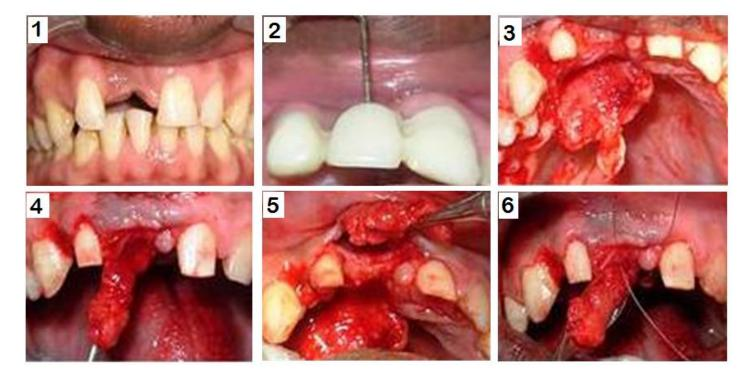



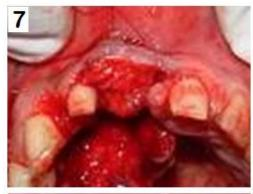

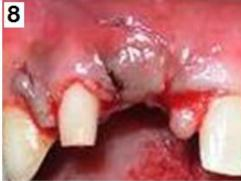

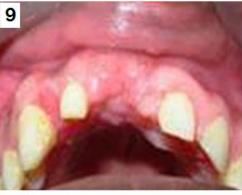

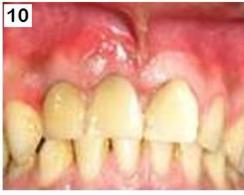

After surgery, a non-steroidal anti-inflammatory (Tab Ibugesic-Ibuprofen+Paracetamol, tds for 5 days) and antibiotic coverage consisting of Amoxicillin 500 mg tid was prescribed for 5 days. Patient instructed not to brush the teeth in the treated area and

placed on 0.2% chlorhexidine gluconate mouthwash (Hexidine–ICPA) twice daily, for one minute, for 4-6 weeks. The sutures were removed 10 days after the periodontal surgery, and the patient presented with a satisfactory soft tissue healing.

During the course of the study, wound healing was uneventful. There were no post-operative complications and patient was satisfied with the results. The increase in the amount of tissue present was adequate to permit placing an esthetic fixed restoration. Initially shrinkage of soft tissue graft occurred but appeared stable thereafter.

Six months postsurgically, there was 4mm gain in buccolingual width with 1.5mm gain in apicocoronal hight. Augmentation resulted in 100% restoration of deficient ridge, with satisfactory improvement in buccolingual and apicocoronal direction [Figure—9]. The construction of fixed restoration was delayed for 2 months. The final esthetics after placement of fixed restoration was acceptable to the patient with superior esthetic results [Figure—10].

[III] DISCUSSION

The case presented refers to the treatment of a Class III alveolar crest defect that involved the area of only one tooth, with satisfactory result. Several therapeutic alternatives have been proposed to correct this type of ridge defects. The previous techniques for ridge augmentation proposed by Abrams12 and Scharf and Tarnow13 used for the treatment of small to moderate Class I defects. These techniques pose difficulty in obtaining required volume because of limited thickness and size of the graft. At the same time, the techniques that involve large graft, such as full-thickness onlay grafts are more prone to cause necrosis 10. In all these techniques, the mesiodistal dimension of the graft matches the mesiodistal dimension of the defect at the time of surgery; however, soft tissue graft undergoes shrinkage. Therefore, multiple surgical procedures may require to achieve predictable results 1, 14, 15. The technique described in this case report was proposed by Gaspirani 11 and allows the graft to be folded before it is placed under the vestibular flap, favoring the gain in tissue volume. Since, the blood supply to the graft is guaranteed; the risk of necrosis is very low. Furthermore, clinically good color match was presented to the adjacent tissues, with less patient discomfort because of a single surgical site.

[IV] CONCLUSION

In this case report, ridge augmentation by using double fold palatal connective tissue pedicle graft showed satisfactory results in an esthetic region with a single surgical procedure that overcomes the limitations of the other soft tissue graft techniques. Clinical studies using large sample size with longDENTAL MEDICINE

しのしなどろし



term analysis are necessary to determine the success rate and predictability of this surgical technique.

[V] CLINICAL SIGNIFICANCE

As the thickness of connective tissue graft is limited in anterior palatal region, this technique is predictable for all types of ridge defects and can be used for routine patients.

FINANCIAL DISCLOSURE

This work is not supported by any financial assistance.

CONFLICT OF INTEREST

The authors declare that they have no conflicts of interest.

REFERENCES

- Seibert JS. [1983] Reconstruction of deformed partially edentulous ridges, using full thickness onlay grafts. Part I Technique and wound healing. Compend Cont Ed Gen Dent 4; 437-453
- Dahlin C, LindheA, Gottlow J, Nyman S. [1988] healing of [2] bone defects by guided tissue regeneration. Plast Reconstr Surgery 81:672-673.
- [3] Bruser D, Bragger U, Lang N, Nyman S. [1990] Regeneration and enlargement of jaw bone using guided bone regeneration. Clin Oral Implants Res 1:22-32.
- [4] Seibert J, Nyman S. [1990] Localized ridge augmentation in dogs. A pilot study using membranes and hydroxyapatite. J Periodontol 61:157-165.
- Nevins M, Melloning J. [1992] Enhancement of the damaged [5] edentulous ridge to receive dental implants: A combination of allograft and Gore-Tex membrane. Int J Periodontics Restorative Dent 12: 96-111.
- Buser D, Dula k, Belser U, Hirt HP, Barthold H. [1993] [6] Localized ridge augmentation using guided regeneration. 1. Surgical procedure in the maxilla. Periodontics Restorative Dent 13: 29-45.
- Wennstrom J. Mucogingival therapy. [1996] Ann Periodontal [7] 1:671-701.
- Allen E, Gainza C, Farthing G, Newbold D. [1985] Improved technique for localized ridge augmentation a report of 24 cases. J Periodontol 56:195-199.
- Gray J, Quattlebaum J. [1988] Correction of localized alveolar ridge defects utilizing hydroxyapetite and a "tunneling" approach: A case report. Int J Periodontics Restorative Dent 8(3): 73-78.
- Siebert J, Salama H. [1996] Alveolarridge preservation and reconstruction. Periodontol 2000 11:69-84
- Gasparini D Orlando. [2004] Double fold connective tissue Pedicle Graft: A Novel Approach for ridge augmentation: Int J Periodontics Rest dent 24; 280-287.
- Abrams L. [1980] Augmentation of the deformed edentulous ridge for fixed prosthesis. Compend Contin Educ Dent 1:205-214.

- Scharf D, Tarnow D. [1992] Modified roll technique for localized ridge augmentation. Int J Periodontics Rest dent 12:415-425.
- Studer SP, Naef R, Schatet P. adjustment of localized alveolar ridge defects by soft tissue transplantation to improve mucogingival esthetics: a proposal for clinical classification and an evaluation of procedures.
- Orth CHF. [1996]. A modification of the connective tissue [15] graft procedure for the treatment of type II and type III ridge deformities. Int J Periodontics Restorative Dent 16:267–277.